







RUNDOWN

MEDIAL BRANCH

LATERAL VIEW

TRANSITIONAL

MRI COMPATIBILITY

SKIN LOCAL

PSILOCYBIN

PNS BLOCK

DISCLOSURES

ROHAN JOTWANI, MD

Advisory board 3D Organon Grant from Meta and Bodyswaps Consultant for Level Ex

R. JASON YONG, MD

Consultant for Medtronic, Nevro, Abbott, and Boston Scientific

YURY RABOTNIKOV, MD

None

DAVID HAO, MD

None

PARDON THE (PAIN) INTERRUPTION

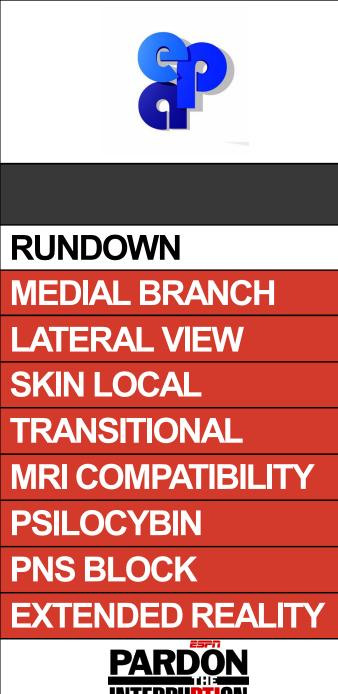

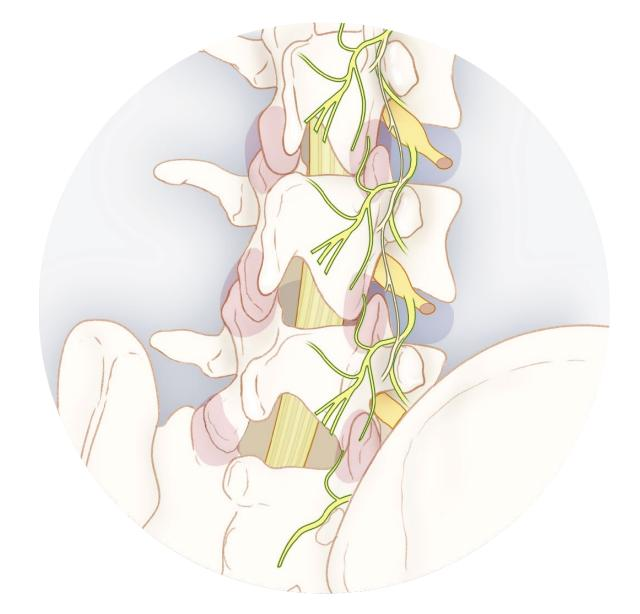

Medial Branch Blocks and Radiofrequency Ablation for Low Back Pain from Facet Joints. Hao et al. Submitted



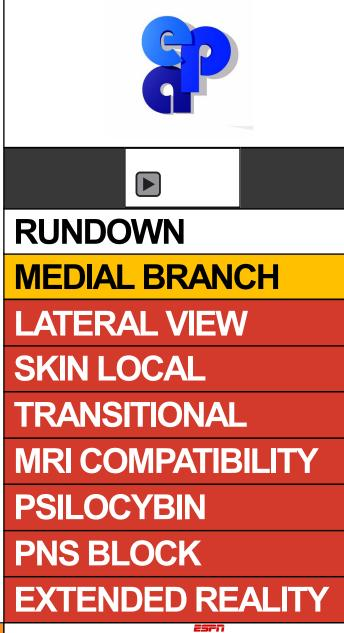





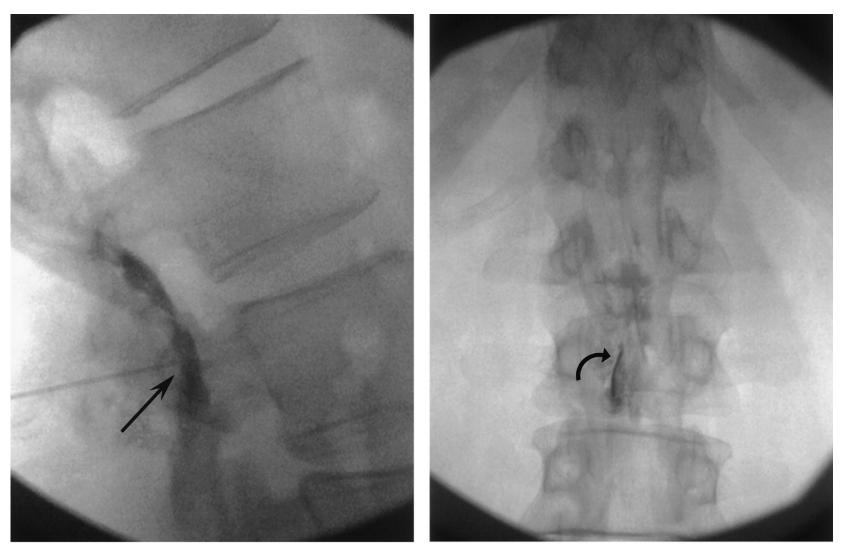

Bartynski WS, et al. AJNR Am J Neuroradiol. 2005 Mar;26(3):502-5. PMID: 15760856; PMCID: PMC7976494.

ROLE OF LATERAL VIEW FOR INTERLAMINAR?

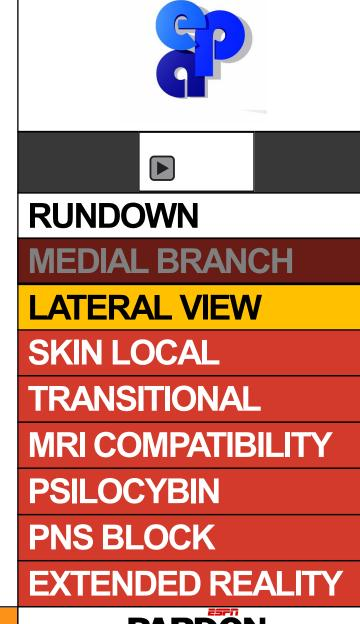



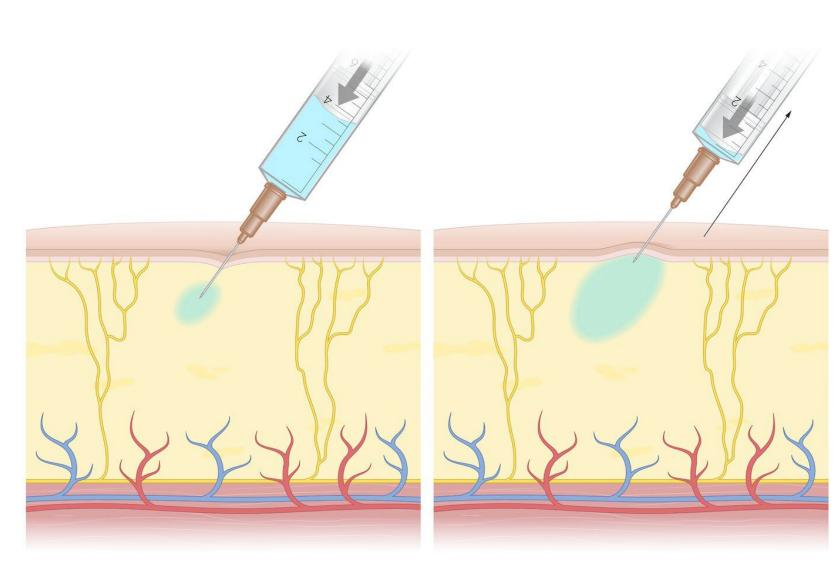

Local anesthetic agents. AMBOSS. https://www.amboss.com/us/knowledge/local-anesthesia/

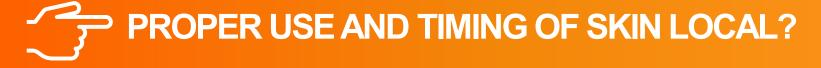

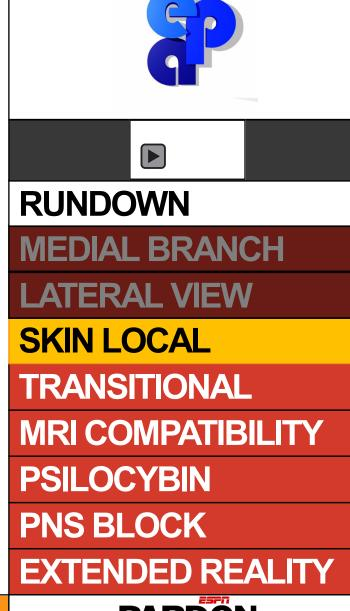





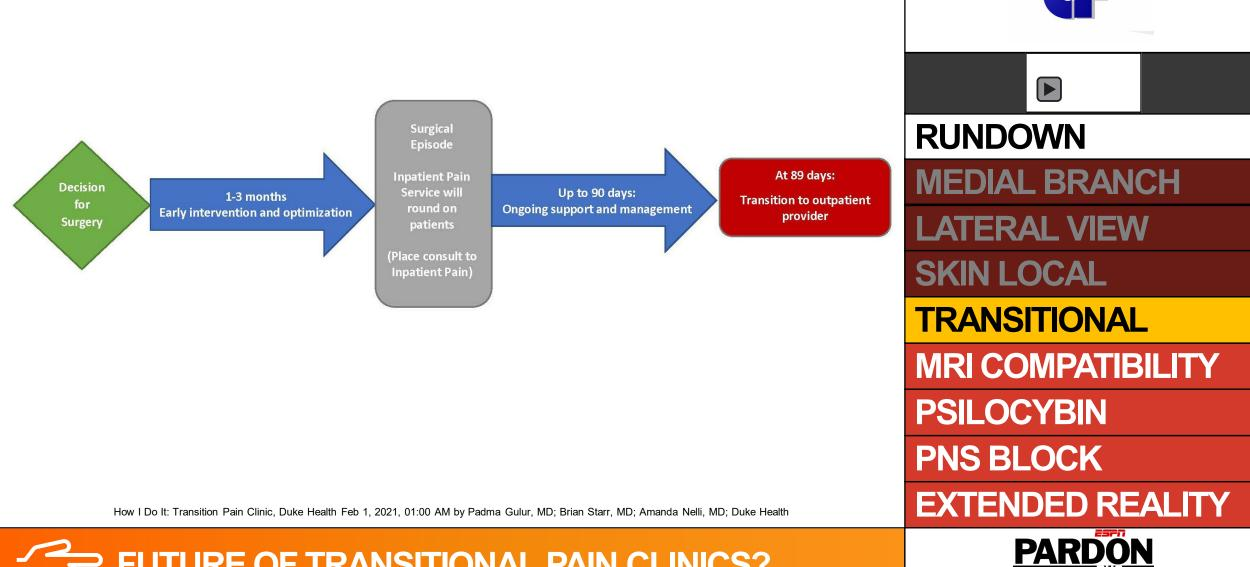

INTERRUPTION

FUTURE OF TRANSITIONAL PAIN CLINICS?



Questions and Answers in MRI. https://mriquestions.com/conditional-implants.html. © 2023 AD Elster, ELSTER LLC All rights reserved.



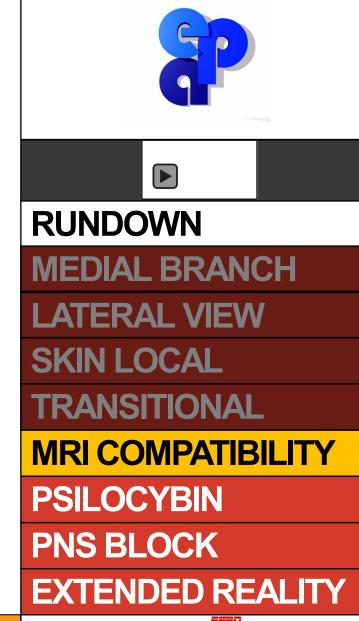



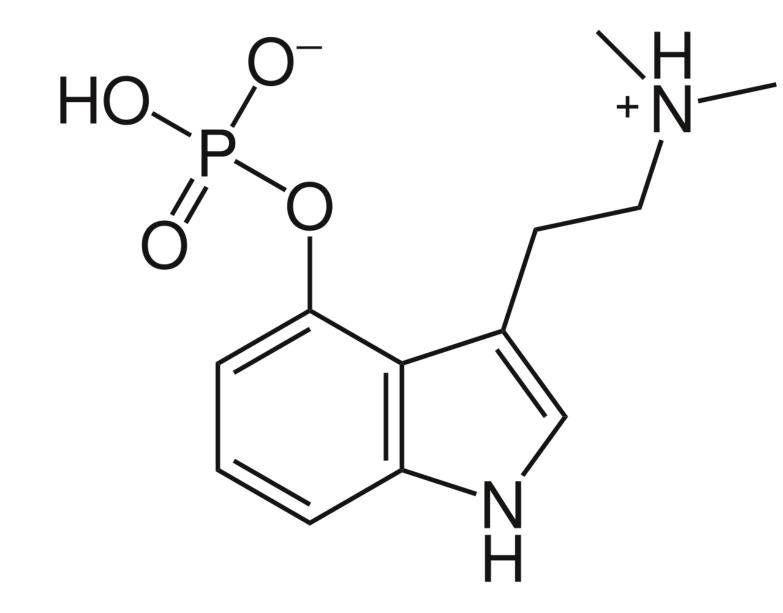

Molecule of the Week Archive. ACS. https://www.acs.org/molecule-of-the-week/archive/p/psilocybin.html



RUNDOWN MEDIAL BRANCH _ATERAL VIEW **SKIN LOCAL** TRANSITIONAL **MRI COMPATIBILITY PSILOCYBIN PNS BLOCK EXTENDED REALITY** PARDON

INTERRUPTION

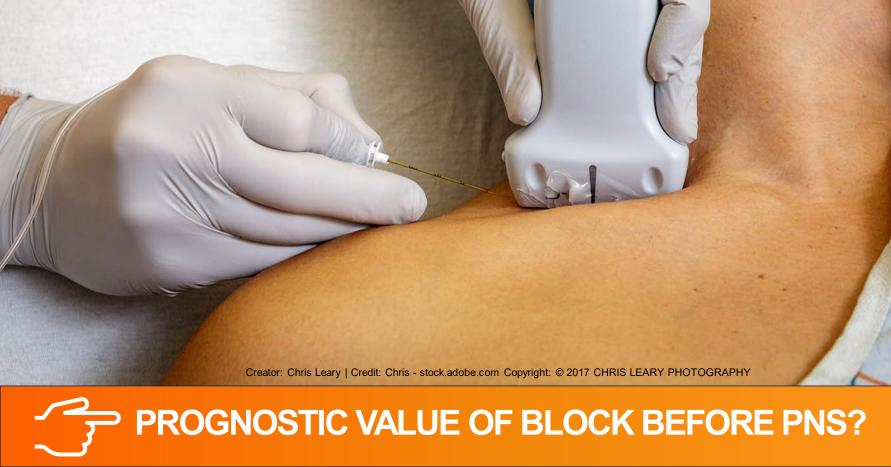



RUNDOWN MEDIAL BRANCH LATERAL VIEW **SKIN LOCAL** TRANSITIONAL **MRI COMPATIBILITY PSILOCYBIN PNS BLOCK EXTENDED REALITY**



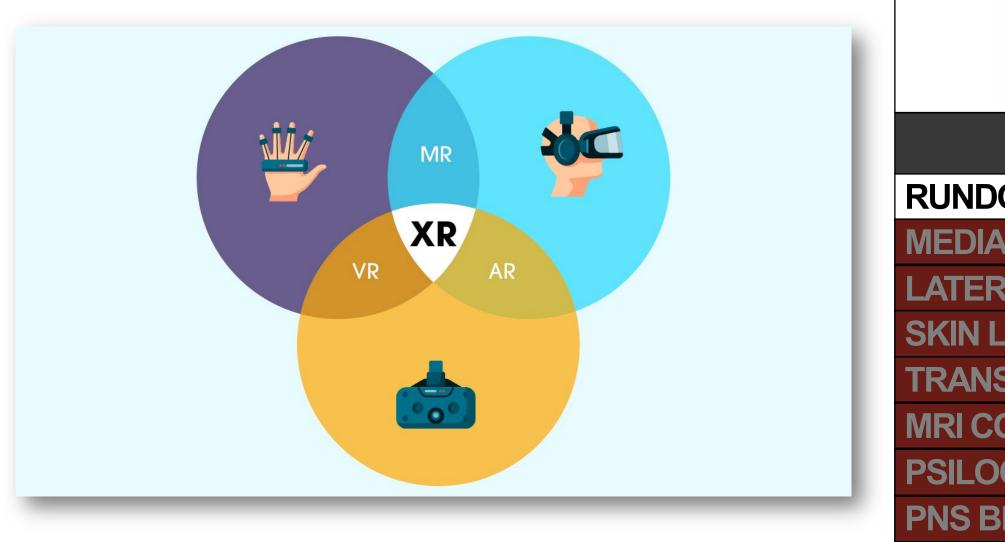

Virtualna Stvarnost. https://virtualnastvarnost.net/en/expanded-reality-xr-all-you-need-know/



RUNDOWN MEDIAL BRANCH LATERAL VIEW **SKIN LOCAL** TRANSITIONAL **MRI COMPATIBILITY PSILOCYBIN PNS BLOCK EXTENDED REALITY**

